

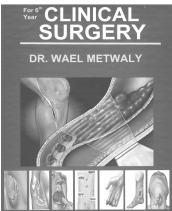

OBSTRUCTIVE JAUNDICE,

PANCREATITIS

&

PERITONITIS

BY DR. WAEL METWALY

<p>★ Clinical</p>  <p>.....</p>	<p>★ Operative</p>  <p>- Exploration of CBD</p>
<p>★ Jars</p>  <p>- Tabes Mesentrica</p>	<p>★ X-rays</p>  <p>➤ <u>ERCP</u> ➤ <u>PTC</u> ➤ <u>T.Tube</u> ➤ <u>CT scan:</u> - Cancer Head Pancreas</p>

EXAMS

- A. Written Questions
- B. Explanations
- C. Cases

A. WRITTEN QUESTIONS

1. OBSTRUCTIVE JAUNDICE

2000

- DD Calcular & Malignant O.J

(10 Marks) دور ثانی

2001

- DD Calcular & Malignant O.J

(15 Marks) دور ثانی

2002

- Discuss Malignant O.J
➤ DD Calcular & Malignant O.J

(15 Marks) دور ثانی
(10 Marks)

2004

- Discuss C/P & Investigations of Stone in CBD

(20 Marks) دور ثانی

2005

- Discuss C/P , Investigations & ttt. of a patient with Stone in CBD
➤ 60-years old male presented by anorexia, loss of weight & painless progressive obstructive Jaundice over the last 3 months .

(20 Marks) دور ثانی

Discuss C/P, Investigations & Treatment

(20 Marks)

2006

- 60-years old male presented by anorexia, loss of weight & painless progressive olive-green Jaundice over the last 3 months . abdominal examination revealed hepatomegaly with palpable tender swelling protruding beyond the lower liver edge.

Discuss C/P, Investigations & Treatment

(20 Marks)

2007

- Compare in a table Calcular & Malignant O.J

(10 Marks)

2008

- 38-years old women presented by severe epigastric pain radiating to the back for the past 3 days. She has noticed that her urine has become dark in color. On examination there was yellowish coloration of sclera.

Discuss Investigations & Treatment

(15 Marks)

2. PANCREATITIS

2003

- Discuss Pancreatic Pseudo-cyst
➤ Discuss symptoms , signs & complications of Acute Pancreatitis

(9 Marks)
(12 Marks)

2004

- Discuss C/P, Investigations & ttt. of Acute Pancreatitis

(20 Marks)

2009

- Give an account on Gastrinoma

(10 Marks) دور ثانی

3. PRITONITIS

2003

- Discuss C/P & Investigations. of Acute Septic Peritonitis
- Discuss **Tabes Mesentrica**
- Discuss Aetiology, C/P & management of Acute Septic Peritonitis

(9 Marks) دور ثانی
(9 Marks) دور ثانی
(20 Marks)

2005

- Discuss Aetiology, C/P & management of Acute Septic Peritonitis

(20 Marks) دور ثانی

2006

- Discuss Aetiology, C/P & management of Acute Septic Peritonitis

(20 Marks)

B. EXPLAIN

THE FOLLOWING STATEMENTS



1. It is essential to administrate Vit. K before surgery to Patient with O. J
(2005 – دور اول - 6 Oct)

- To correct bleeding tendency as O.J associated with decrease Bile salts & so associated with defective absorption of fat soluble vit. as Vit. K

2. It is important to have a high fluid intake in patient with O. J
(2005 – دور اول - Kasr)

- To protect against Renal Failure, As absence of bile salts from intestine → Absorption of bacterial Endotoxins → Renal vasoconstriction

C. CASES



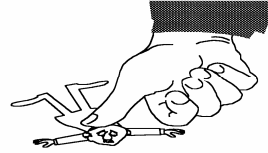

Case [61] [Calcular O.J]

A 40-years-old obese female presented with progressive jaundice , she gives history of multiple episodes of colicky Rt. Upper quadrant abdominal pain after ingestion of fatty food

- *Discuss the Management?*

Case [62] [Malignant O.J]

A 60-years old male presented by anorexia, loss of weight & painless progressive obstructive Jaundice over the last 3 months .

(2005 – دور أول - Kasr)

- *What is the provisional diagnosis?*
- *What are the C/P & Investigations?*
- *Discuss the Treatment?*

Case [63] [Malignant O.J]

A 60-years old male presented by anorexia, loss of weight & painless progressive olive-green Jaundice over the last 3 months . abdominal examination revealed hepatomegaly with palpable tender swelling protruding beyond the lower liver edge.

(2006 – دور أول - Kasr)

- *What is the provisional diagnosis?*
- *What are the investigations would you order?*
- *Discuss the Management?*

Case [64] [Malignant O.J]

A 38-years old women presented by severe epigastric pain radiating to the back for the past 3 days. She has noticed that her urine has become dark in color. On examination there was yellowish coloration of sclera.

(2008 – دور أول - Kasr)

- *What is the provisional diagnosis?*
- *What are the Investigations & Treatment?*
- *What are the possible complications of treatment?*

Case [65] (Acute Pancreatitis)

A 33-years-old alcoholic male shows up in the emergency room with epigastric pain that began 12 hours ago. The pain radiates straight through to the back . he vomit twice . Abdominal examination shows tenderness & muscle guarding in the upper abdomen with mild tachycardia

- *What is the Management?*

Case [66] (Pancreatic Pseudo-cyst)

A 32-years-old male who was recovering from an episode of acute pancreatitis attended the out-patient department with an Pulsatile epigastric mass

- *Discuss the Management?*

بسم الله
GOOD LUCK
Dr. WAEL